







The NSpine Arosa Winter Masterclass - an exceptional event

Our special "Masterclass" is now established as the premier case discussion forum; renowned not only the discussion of complex cases, but importantly for the engagement and the friendly atmosphere of the debates.

Each Masterclass combines 12 hours of CME accredited sessions together extended free time for informal networking and other pursuits.

Many of our participants return each year confirming the event as their most valuable professional learning experience.

Included in your package is the course fee, hotel accommodation and breakfast, as well as networking dinners in the Hotel Kulm's famed restaurants. Partners and families are welcome to attend.

Set against the stunning backdrop of the Swiss Alps, the Kulm Hotel in Arosa affords the perfect location to encourage clear thought and debate in the NSpine sessions balanced with the splendors and relaxation of winter recreation in your free time.



JAN MAN

Bronek Boszczyk,
Spine Surgeon | NSpine Founder

Programme

Format

- Case based interactive discussions.
- The complexity is at expert level and covers unusual cases, technical challenges, custom solutions and complications typically around 30 cases are covered per day
- Each Masterclass group includes 4 sessions (total of 12 hours)
- Delegates may book onto multiple groups
- Faculty and cases differ between groups
- · Each day is concluded with a networking dinner

Schedule

Sunday 16:15 - 19:30	Monday 8:30 - 11:45	Monday 16:15 - 19:30	Tuesday 8:30 - 11:45			Wednesday 16:15 - 19:30			Friday 8:30 - 11:45	Friday 16:15 - 19:30	Saturday 8:30 - 11:45
	Gro	up 1									
Group 1			Group 2								
								Group 3			

Accreditation

 The event has been accredited with 36 European CME credits (12 per group)



Content

- Deformity / Min Invas Degenerative challenges are the primary focus with trauma and tumour featured in specific cases
- Discussions and cases can however expand into any area of interest especially complex subspecialty cases

Topics

- Paediatric deformity

Early onset scoliosis

Congenital and syndromic scoliosis

Dysraphic condition and myelomeningocele

Caudal regression

Adolescent idiopathic scoliosis

Spondylolisthesis

Growth modulation

Complex reconstructive techniques

Cervical deformity

Paediatric trauma

Paediatric tumours

Neuromonitoring incidents

Topics

- Adult deformity and degeneration

MIS and lateral techniques

ALIF / OLIF / XLIF / TLIF

Advanced reconstructive techniques

Advanced pelvic fixation techniques

Spinal endoscopy

Cervical and lumbar arthroplasty

Cervical deformity

Cervical myelopathy

Osteoporotic deformity

Post traumatic deformity

Rheumatoid instability

Revision surgery

Faculty

Confirmed Faculty (status November 2022)

6 expert international faculty moderate and discuss cases each day.

Most faculty change for each group with different cases being presented for each group.

Please note that as clinicians with patient responsibility, faculty and faculty allocations are potentially subject to change.

Group 1













Group 2













*attending from 18th onward

Group 3













Delegates may bring and present own cases

Open and honest discussion is at the heart of this meeting

Case Program Group 1

Case duration is 10-15 minutes each. Where applicable surgical videos are added.

Of the below case options approximately 40 will be presented and discussed in this group. Delegates will be contacted before the event to mark which cases are of greatest interest. Delegates will also be able to request other case pathologies and to submit own cases to make up a total of around 50 cases.





Sun 15th - Tue 17th Jan 2023











Accredited with 12 CME points

Paediatric Deformity

Reconstructive spondylolysis repair in 14 yo soccer player

Spondylolysis repair - worst outcome

13 yo Posterior reduction and monosegmental fusion for spondylolisthesis grade 4 High Grade spondylisthesis in a 13 yo, laparoscopic assisted surgical management

Complications and dilemmas in a high grade spondylolisthesis in 14 yo

6 yo Motion preserving correction of lumbar congenital kyphosis

Kyphectomy and growth friendly strategy in a 2.5 yo

Spinal lengthening in 9yo with previous perinatal gibbus resection

6 yo Opening wedge osteotomy for correction of severe thoracic congenital scoliosis

Multi-stage surgery in large paediatric deformity

Revision VCR in high grade kyphoscoliosis complicated by complete MEP loss in 6 yo

9 yo Severe kyphoscoliosis with paraparesis in neurofibromatosis - surgical management

Complex Omega buckling collapse deformity in a 15 yo with NF

Severe atlantoaxial instability in syndromic (Marfan-like) teenager

17 yo Sacral agenesis - correction within the sacroiliac joints

10 yo C1 osteotomy for correction of severe atlantoaxial rotational dislocation

2yo C1-2 luxation in Down's syndrome with myelopathy - reduction and fusion

12 yo AP correction of congenital cervical kyphosis with posterior dislocation of C3

18 yo NF and 140 deg cervical kyphosis complicated by Bezold-Jarisch reflex during surgery

2 yo cervical kyphosis in Larsen's syndrome - surgical challenges

Where did that come from - Newly presenting 15 yo AIS with 150 degree curve

Selective posterior thoracic AIS scoliosis correction

Back to the front-still a role for anterior AIS correction surgery?

Selective anterior thoracic VBT scoliosis correction

Carbon-composite semiflexible correction of AIS

Double VBT in AIS

Retrophrenic / retropleural thoracolumbar VBT in 14 yo with Marfan Syndrome

Revision in failed VBT

'Everyday's a schoolday' Learnings from the IONM team and assistive technologies in the operating room

Adult Deformity and Degenerative

22 yo Gaines procedure for lumbosacral spondyloptosis

Surgical management of 41 yo with multiple hemivertebra

Gradual internal distraction strategy in congenital scoliosis salvage in an adult with type 1 respiratory failure

LIF assisted salvage in later spine deformity management

42 yo Hemivertebra resection at C1

Managing basilar invagination in atlas assimilation

Transforaminal endoscopic decompression on 87 yo with decompensated degenerative scoliosis and radicular pain

Endoscopic lumbar interbody fusion on 58 yo with degenerative spondylolisthesis

Awakened full endoscopic anterior cervical foraminotomy on 36 yo with cervical foraminal disc herniation

Transforaminal endoscopic decompression for multilevel calcified thoracic disc herniation

Anterior microsurgical resection of giant calcified transdural thoracic disc herniation

Endoscopic revision surgery for ventral spinal cord compression after transthoracic resection ossification of the posterior longitudinal ligament Vertebral artery transposition for radicular compression in adult

Correction of severe osteoporotic adult deformity following failed vertebroplasty

Tumour and Trauma

3 yo Traumatic dislocation of the odontoid apophysis

18 month old infant with traumatic cervical spine injury

Posterior cervical ligamentous injury in child

Traumatic craniocervial dissociation and displaced condyle fracture in adolescent

Anterior atlantoaxial fixation for complex odontoid fracture in the elderly

10 yo Huge Aneurysmatic bone cyst at the craniocervical junction

10 yo Aneurysmatic bone cyst at C5 - surgical treatment

8 yo Recurrent osteoblastoma at the lateral mass of C1

AP resection of large ABC at L4 in 10 yo

En-bloc, single stage resection of Pancoast tumour

Delegates may bring and present own cases

Open and honest discussion is at the heart of this meeting

Tue 17th - Thu 19th Jan 2023

Case Program Group 2

Case duration is 10-15 minutes each. Where applicable surgical videos are added.

Of the below case options approximately 40 will be presented and discussed in this group. Delegates will be contacted before the event to mark which cases are of greatest interest. Delegates will also be able to request other case pathologies and to submit own cases to make up a total of around 50 cases.















Paediatric Deformity

Active Spinal Tuberculosis with progressive deformity in a child

Severe Lumbosacral kyphosis - Post TB

15 year old male with Post infective kyphosis of 120 degrees. - Closing-Opening wedge osteotomy

Fixed Rotary subluxation of C1 and C2 in a 13 year old Female

Endoscopic resection of Dens in 17 yo with respiratory compromise

VBT in young child - challenges in growth modulation

Achondroplastic thoracolumbvar deformity - surgical strategy

Surgical management of rigid thoracic kyphosis

Revision strategy in VBT overcorrection

Retropleural hybrid VBT in high grade thoracolumbar neuromuscular scoliosis

Muscle splitting thoracic growing rod construct in syndromic kyphoscoliosis in 4 yo m with spondylometaphyseal dysplasia

Carbon-composite correction of hyperlordosis in 11 yo m with MMC

Carbon-composite thoracic AIS correction

Semi-flexible kyphoscoliosis correction in blind syndromic 13 yo f with involuntary repetitive flexion motion

13 yo with congenital scoliosis with thoracic bar and progression - Bar excision and open wedge osteotomy

13 yo with intraop anterior spinal artery syndrome during deformity correction treated with vasolytic epidural injection

Surgical management in balancing Scheuerman Kyphosis

Adult Deformity and Degenerative

Simultaneous Decompression through Single-stage Mini-thoracotomy for Concurrent OPLL and OLF at the Same Thoracic Level Minimially Invasive, retropleural resection Giant Thoracic disc in 46 year old male with myelopathy

An octagenarian patient with NIC: Enbloc removal of ligamentum flavum with biportal endoscopic technique.

Interlaminar endoscopic lumbar discectomy with laminar levering technique on 35 yo with huge upward migrated disc herniation

37-yo with NIC due to lumbar stenosis: full-endoscopic over-the-top decompression

Full endoscopic nerve root decompression on 78 yo with a post-operative neurological deficit after adult spinal deformity correction with PSO

'Day case' Surgery for spinal stenosis, over the top technique, in 84 yo

Microscopic Foraminal decompression in 76 year old female with Spondylolisthesis

A 67-yo complaining of unilateral radicular leg pain with isthmic spondylolisthesis: full-endoscopic lumbar foraminotomy

Spine plastic surgery: How I do it with endoscopy

A 54-yo with chronic facet joint syndrome: How I manage it with radiofrequency

Syringomyelia management in 51 yo with TB meningitis

Transpedicular endoscopic cement fragment removal on 75 yo with myelopathy after vertebroplasty

Complication of decompression in 56 yo with Chiari malformation and syringomyelia

Extended trans-oral decompression and reconstruction in 33 yo with previous history surgery as a child

Staged correction of adult osteoporotic thoracic kyphosis

Multilevel ALIF in correction of adult degenerative scoliosis

Hybrid ALIF and TDR in degenerative scoliosis

Adult anterior spine revision surgery of congenital lumbar deformity correction

Tumour and Trauma

Jeffersons fracture with subluxation - Monosegmental fixation

Thorocolumbar fracture with Load sharing classification > 7

L5 Giant cell tumour - Posterior and anterior approach

Comminuted Odontoid fracture with C1 fracture

Severe back pain with insufficiency fractures in a 20 year old male - Oncogenic osteomalacia

Disappearing bone disease - Gorhams disease of cervicothoracic region with rapid collapse

Novel technique for treating extensive spinal extradural haematoma in 61 yo with autoimmune haemolytic anaemia

Surgical management of Cervical Chroma in 73 yo

En-Bloc resection of intramedullary tumour in 39 yo

Far lateral approach to Craniocervical Junction in tumour

Approach to cervicothoracic tumour in 34 yo

Surgical management of Thoracic intramural lesion 28 yo

I surgery worth it? 28 yo with osteogenic sarcoma

Delayed complete excision 7 segment intramedullary tumour in 16 yo

En bloc resection sacral chroma in 50 yo

Management of unidentified cervical spine lesion in 13 yo

Double level thoracic aggressive haemangioma with spinal cord compression

Mosaical schwannoma with multiple lesions

Delegates may bring and present own cases

Open and honest discussion is at the heart of this meeting

Case Program Group 3

Case duration is 10-15 minutes each. Where applicable surgical videos are added.

Of the below case options approximately 40 will be presented and discussed in this group. Delegates will be contacted before the event to mark which cases are of greatest interest. Delegates will also be able to request other case pathologies and to submit own cases to make up a total of around 50 cases.















Paediatric Deformity

13 yo with NFI scoliosis associated with malignant dural ectasia

Can GR be removed in a 10 yo patient when scoliosis is completely corrected to preserve mobility of the spine?

Graduation from thoracopelvic MAGEC to selective thoracic fusion in 13 yo

Correction of severe cervical kyphosis in a 12 yo patient with NFI

Correction of severe thoracic postlaminectomy kyphosis in an 8 year old patient

Lumbopelvic reconstruction in 18 month old with sacral and lumbar agenesis and caudal regression

Thoracic muscle splitting combined temporary epiphysiodesis and growing rod construct in syndromic 9 yo f with EOS

Combined concave release and MAGEC in 9 yo with EOS and arthrogryposis

Complex cervical congenital deformity with Sprengel variant in 6 yo - surgical management

17 yo with persistent pain 3 y after deformity correction. Diagnostic and therapeutic strategies (and surprises), how to deal with it

11 yo EOS, treatment strategy in the Netherlands

12 yo PWS, treatment considerations with scoliotic curve progression.

17 yo persistent pain after 360 fusion, discussion about (diagnostic and therapeutic) strategy

Selective thoracic correction with carbon-composite in syndromic scoliosis

13 yo progressive neuromuscular thoracic curve, treatment strategy

Lumbar VBT in myelomeningocele scoliosis

18 yo progressive double curve with compplaints, treatment options

Combined convex concave Z-plate costoplasty for persistent rib hump after AIS surgery

Adult Deformity and Degenerative

A 65-year-old male present with unilateral radicular leg pain following PLIF L45: When is only an endoscopic approach indicated in lumbar stenosis with a deformed degenerative spine?

Chronic low back pain following lumbar discectomy: 9-point percutaneous lumbar annuloplasty

The swimming technique with endoscopy in the spinal canal

Revision Case in TELD endoscopic

Endoscopic transforaminal Discectomy on a caudaly sequestred herniation

Extraforaminal LDH L5/S1 - a Case for coming transforaminal endoscopic?

"Tumor Case" -Radiculopathy L3 due to a bony lesion intraforaminal

Over the top decompression endoscopical interlaminar approach

Endoscopic Lumbar fusion L3/4

64-yo with multi-level CSM from C4 to C7: what is the best MIS solution?

60 yo F ASD, treatment strategy and aftermath.

47 yo M. AS, treatment strategy

Hybrid TDR in lumbar disc degeneration

Revision surgery in lumbar TDR

Multi level lumbar TDR in early degenerative scoliosis with 10 y follow up

82 yo persistent back pain and radicular claudication L4 and L5 bilateral: how to treat? fusion or not

67 yo persistent back pain and radicular pain L4, kyphotic spine: how to manage this deformity

70 yo back pain, sciatica, kyphoscoliosis: which strategy? all in one or staged surgery?

67 yo back pain, pain in the thigh both side, leaning forward: important imbalance: what kind of correction?

57 yo anterior imbalance, back pain, referred pain in the right thigh: decompression alone or with fusion?

45 yo with radicular pain L5: how to analyse and build the surgical strategy

55 yo failed L5/S1 TLIF with huge imbalance: how to analyse and build the surgical strategy

79 yo how to manage this double curve scoliosis with L4 radicular pain

72 yo severe kyphoscoliosis: is surgery an option? if yes how do you plan the correction?

Spondylolisthesis L5/S1 II n. Meyerding in osteporotic spine-nice result but... getting worse and how to solve it

Basilar invagination treated with operative C1/C2 distraction in adult

Adult with multiple cervical decompressive surgeries and recurrent adjacent stenosis

Tumour and Trauma

L1# A3 - MIS including Spinejack

Complex sacropelvic fracture reduction and fixation

Odontoid fracture - reduction and stabilisation via vertebral body stent

Direct repair for Jefferson fracture

Primary bone tumour posterior elements thoracic spine in adolescent

10 vo with solitary neoplastic lesion in cervical spine

Cervical en-bloc resection of chondrosarcoma complicated by vertebral artery injury

Giant thoracic MPNST in adolescent

Delegates may bring and present own cases

Open and honest discussion is at the heart of this meeting

Venue

Arosa is located at the end of the romantic Schanfigg Valley at an altitude of about 1800 metres above sea level. Surrounded by an impressive range of mountain peaks, the Kulm Hotel provides a haven of tranquility. With comfortable meeting rooms on-site along with several leading restaurants, the setting is ideal for a case based masterclass.



Getting there

Although Arosa is nestled deep in the Swiss Alps, it can be reached by car and rail from all over Europe. Zurich airport is only a short journey away for international travel.

By air Zurich airport provides the best flight access. Car transfer from Zurich airport to Arosa takes abut 2 ½ hours with several professional providers available online. Alternatively take the train from the airport or Zurich Main Station to Chur and then on to Arosa.

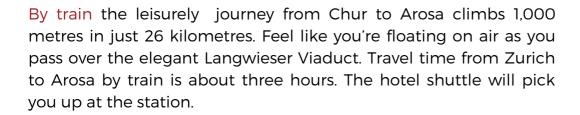

By car take the A3 to Chur and follow the signs to Arosa. Approximately 45 minutes and 361 curves later, you will reach your destination. Winter tires are essential and snow chains or four-wheel drive may be required in the event of heavy snow. Driving experience in winter conditions is useful.

Alternatively leave your car in the multi-storey car park in Chur (Park & Ride, next to the train station, approx. CHF 10/day) and take the train to Arosa.



Helicopter transfer to Arosa is available from Zurich airport as well as from Chur.

The Kulm concierge will be happy to advise you on travel logistics.







www.nspine.com

What to expect as delegate

The NSpine Winter Masterclass is about personal learning, delivered in a learner-centric environment. It is an exceptional learning and networking opportunity.

As the name Masterclass suggests, our delegates are all competent and proficient in the subject matter. They attend the Masterclass to learn from Experts the key tips & tricks to manage the most complex and rare cases - gaining pearls of wisdom that otherwise may take years to acquire.

Our Masterclass faculty are charged to act as facilitators rather than Teachers; they encourage active and energetic case discussion.

We aim to cover at least 20 cases during each day. Case presentations are targeted to last 15 minutes, however, there is no official time limit - our faculty facilitators can extend the time period if they see good and fruitful debate. Each full day contains 6 hours of CME accredited educational case discussions.

The Masterclass is structured to allow a midday break 11.30 - 16.30 to allow delegates and faculty to network, relax and enjoy the winter atmosphere.

Bring your family

Families and partners are explicitly welcome - Kulm is a very family friendly hotel. Each evening is concluded with a networking dinner at the hotel (or across the road). The numerous restaurants are all of excellent quality.

Without exception, our delegates have found this meeting to be one of the most rewarding educational and networking experiences. Many lasting professional friendships have been forged in Arosa.

We would be delighted to welcome you to our Masterclass!



Testimonials

Back

Great meeting, great cases, great participants and fun atmosphere.

- UFUK AYDINLI Turkey

evious

This is the meeting I learn most at!

- CIARAN BOLGER -

The course was absolutely fantastic with participants of highest calibre. I honestly enjoyed every single moment - both professionally and socially!

- MARCEL IVANOV -

The NSpine course conducted at Arosa was an unique 'one-of-a-kind' event. The selection of the venue, the city and the faculty were beyond expectations.

- RISHI KANNA -

A thoroughly enjoyable meeting, with great discussions, comfortable venue and very well organised. I learnt a lot.

- DAVID CHOI -

Thank you very much for this super meeting and having me in the faculty. I have enjoyed the discussions and I've learned a lot. Congratulation for the excellent organization.

- DEZSÖ JESZENSZKY -

Switzerland

Once again a great event. I had the opportunity to learn relevant new strategies.

- CLAUDIA LAMARTINA -

The NSpine meeting in Arosa was excellent yet again. I learn something new everytime. We had outstanding faculty and very valuable discussions.

- AREENA DSOUZA -

Best meeting I've ever been on.
Congratulations and thank you to
all the faculty, delegates and
industry for their hard work and
contribution.

- DARREN F. LUI -

UK

Formal CME evaluation and feedback consistently indicates substantial educational value

Great meeting, excellent case range and complexity.

- JEREMY REYNOLDS -

UK

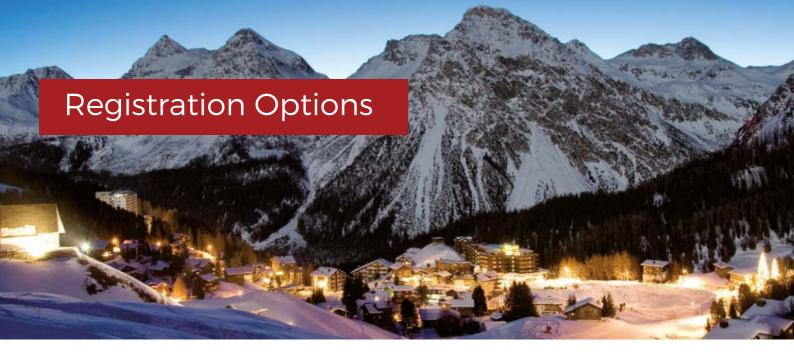

Delegates may choose to attend one or more groups. Faculty and cases differ for each group. Registration includes accommodation and dinners (both at Kulm) as indicated.

Partners and families are welcome. Double room bookings include dinners for two persons.

Children under 2 are free. Please book older children with Kulm directly.

Please note that the double room attendance includes only one course pass.

Groups

Group 1: 15 - 17 January (4 sessions / 2 nights) Sun pm - Tue am (incl)

Group 2: 17 - 19 January (4 sessions / 2 nights) Tue pm - Thu am (incl)

Group 3: 19 - 21 January (4 sessions / 2 nights) Thu pm - Sat am (incl)

Pricing	Single Room	Double Room				
1 group	€1100 includes 2 nights / dinners / breakfast / 4 session course	€2000 includes 2 nights / dinners / breakfast / 4 session course (1 person*)				
2 groups	€2100 includes 4 nights / dinners / breakfast / 8 session course	€3700 includes 4 nights / dinners / breakfast / 8 session course (1 person*)				
all groups	€2900 includes 6 nights / dinners / breakfast / 12 session course	€5400 includes 6 nights / dinners / breakfast / 12 session course (1 person*)				

^{*}For additional spouse / partner pass rates - 160 Euros per day / 320 Euros per group. Please contact info@nspine.com for further details.

Swiss VAT registration pending

Confirmed Industrial Partners and Sponsors

NSpine looks forward to welcoming our industrial partners who add valuable technical knowhow and insight to the discussions













